

Article

Assessment of Differences in the Dimensions of Mandible Condyle Models in Fan- versus Cone-Beam Computer Tomography Acquisition

Bartosz Bielecki-Kowalski * and Marcin Kozakiewicz

Department of Maxillofacial Surgery, Medical University of Lodz, 113 Żeromskiego str, 90-549 Lodz, Poland; marcin.kozakiewicz@umed.lodz.pl

* Correspondence: bartoszbkowsk@gmail.com; Tel.: +48-42-639-3068

Citation: Bielecki-Kowalski, B.; Kozakiewicz, M. Assessment of Differences in the Dimensions of Mandible Condyle Models in Fan- versus Cone-Beam Computer Tomography Acquisition. *Materials* **2021**, *14*, 1388. <https://doi.org/10.3390/ma14061388>

Academic Editors:
Bruno Chrcanovic
and Antonio Scarano

Received: 31 January 2021

Accepted: 8 March 2021

Published: 12 March 2021

Publisher's Note: MDPI stays neutral with regard to jurisdictional claims in published maps and institutional affiliations.



Copyright: © 2021 by the authors. Licensee MDPI, Basel, Switzerland. This article is an open access article distributed under the terms and conditions of the Creative Commons Attribution (CC BY) license (<http://creativecommons.org/licenses/by/4.0/>).

Abstract: Modern treatment in the field of head and neck surgery aims for the least invasive therapy and places great emphasis on restorative treatment, especially in the case of injury and deformation corrective surgery. More and more often, surgeons use CAD/CAM (Computer-Aided Design and Computer-Aided Manufacturing) tools in their daily practice in the form of models, templates, and computer simulations of planning. These tools are based on DICOM (Digital Imaging and Communications in Medicine) files derived from computed tomography. They can be obtained from both fan-beam (FBCT) and cone-beam tomography (CBCT) acquisitions, which are subsequently segmented in order to transform them into a 1-bit 3D model, which is the basis for further CAD processes. Aim: Evaluation of differences in the dimensions of mandible condyle models in fan- versus cone-beam computer tomography for surgical treatment purposes. Methods: 499 healthy condyles were examined in CT-based 3D models of Caucasians aged 8–88 years old. Datasets were obtained from 66 CBCT and 184 FBCT axial image series (in each case, imaging both mandible condyles resulted in the acquisition of 132 condyles from CBCT and 368 condyles from FBCT) and were transformed into three-dimensional models by digital segmentation. Eleven different measurements were performed to obtain information whether there were any differences between FBCT and CBCT models of the same anatomical region. Results: 7 of 11 dimensions were significantly higher in FBCT versus lower in CBCT ($p < 0.05$).

Keywords: mandible condyle; anatomy; fan-beam computed tomography; cone-beam computed tomography; radiological modeling; CAD/CAM; segmentation

1. Introduction

Currently, computer tomography (CT) scanning is widely described as the golden standard of imaging techniques of the head and neck [1]. The accurate, constantly improved resolution of CT allows surgical procedures to be planned more accurately. Modern surgical treatment of head and neck diseases aims at performing the least invasive procedures and places great emphasis on reconstructive treatment, especially in traumatology and reconstructive surgery [2]. More and more often, surgeons use CAD/CAM tools in the form of models, templates, and computer simulations before performing procedures [3–5]. Medical files obtained during computed tomography (DICOM) are the basis on which these tools are created [6].

The last decade has seen widespread use of a new technique in the acquisition of tomographic images: cone-beam computed tomography. It is used in traumatology [7], orthognathic surgery [8], temporomandibular joint disorders [9], infections treatment [10], and tooth and cyst removal [11]. Radiological modality is an intriguing tool for treatment planning in implantologic treatment [12], prosthodontics [13], and orthodontic treatment [14], but it is not without its disadvantages [15].

DICOM files can be obtained both from fan-beam and cone-beam tomography studies. They subsequently undergo a segmentation process which transforms them into a 1-bit 3D model, which makes up the foundation for further CAD processes. Both of these types of tomography are an excellent tool for scientists conducting anthropometric research [16].

The aim of the study was to compare anatomical measurements of the mandibular condylar region obtained from the fan-beam tomography and cone-beam tomography in the context of their suitability for planning further surgical treatment.

2. Materials and Methods

Approvals from the bioethics committee at the Medical University of Lodz (numbers: RNN/125/15/KE and RNN/738/12/KB) were obtained for the study. The DICOM files were found in the databases of medical institutions. The authors had no direct contact with humans. The study dealt exclusively with the transformation of computer files.

Four hundred ninety-nine mandibular condyles were examined in CT-based 3D models of Caucasians aged 8–88. Datasets were obtained from CBCT using a Carestream CS 9300 3D scanner (Carestream Dental LLC, Atlanta, GA, USA) and a 320-MDCT (Multidetector Computed Tomography) volumetric scanner (Aquilion ONE, Toshiba, Otawara, Japan). Sixty-six CBCT and 184 MDCT images (imaging both mandible condyles resulted in acquisition of 132 condyles from CBCT and 368 condyles from FBCT) were acquired after a procedure of anonymization [17] from the Maxillofacial Surgery Clinic Database. The FoV (Field of View) of CBCT images was 17×13.5 cm. Images of patients suffering from degenerative lesions in the temporomandibular joint (TMJ) region (for example, ankylosis) and modeling changes in the mandibula (tumor growth, dysplasia) were excluded. The following were also excluded: post-traumatic tomography images in the region of the mandible, after open rigid internal fixation (ORIF) and after resection of mandible patients, low quality tomographic images, and numerous artifacts. DICOM axial image series were transformed into three-dimensional models of bone-use segmentation. Bone segmentation was performed using global thresholding defined for the CBCT and the FBCT by individual histogram analysis according to Baillard and Barillot's protocol [18]. Subsequently obtained models were subjected to measurements. Segmentation, model preparation, and measurements were performed in Mimics 17.0 software (Materialise, Leuven, Belgium). The mandibular bone was semiautomatically delineated by using a global threshold algorithm. The computer-suggested bone threshold values were visually confirmed in order to allow for the best segmentation overlap with the original image of the condyles. For all models, the posterior ramus line (base line) was determined based on the algorithm described by Neff [19] (Table 1; Figure 1).

Table 1. Methods for application of anatomical measurements.

Measurement	Starting Point of Measurement	End Point of Measurement	Comment
Length_neck_basal	Lowest point in semilunar notch	Most backward point at point of semilunar notch	Measured perpendicularly to the baseline
Length_neck_top	Most forward point at the level of the condylar head reference line described by Neff [19]	Most backward point at the level of the condylar head reference line described by Neff [19]	Measured perpendicularly to the baseline
Distance_sigmoidnotch-necktop	Most forward point of length_neck_basal	Most forward point of length_neck_top	
Height_neck	Length_neck_basal	Length_neck_top	Measured parallel to the baseline
Length_neck_middle	Most forward point at the level of $\frac{1}{2}$ of height_neck	Most backward point at the level of $\frac{1}{2}$ of height_neck	Measured perpendicularly to the baseline
Ramus height	Lowest point of the Ramus height	The highest point of the Ramus height	Measured parallelly to the baseline
Width_neck_basal	Most mesial point at level of length_neck_basal	Most distal point at level of length_neck_basal	Measured in frontal projection perpendicularly to the baseline
Width_head	Variable	Variable	The widest measurement of the head of the mandible measured in the frontal projection perpendicularly to the baseline
Thickness_sigmoid_notch	Variable	Variable	Width measured 1 mm below the sigmoid notch measured in the frontal projection perpendicularly to the baseline
Angle_posteriorline-notchpoint			Angle between the lowest point in the semilunar notch, the lowest point on the baseline line, and the baseline line itself
Height_neck_new_classification	Medial arm of angle_posteriorline-notchpoint	Medial arm of the angle carried out by the most forward points of length_neck_top	Corresponding angles

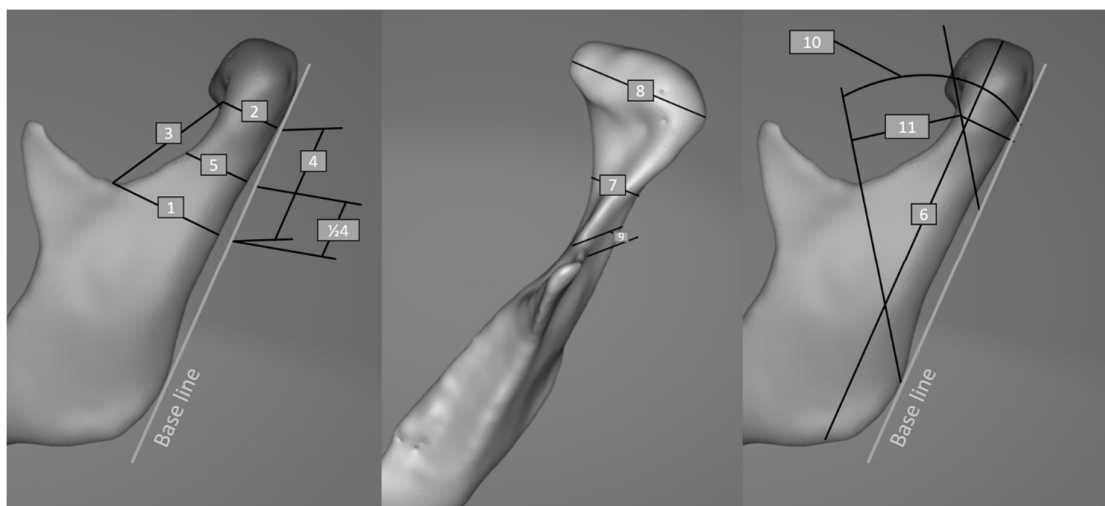

Figure 1. Anatomical measurements: (1) length_neck_basal, (2) length_neck_top, (3) distance_sigmoindnotch-neck top, (4) height_neck, (5) length_neck_middle, (6) the Ramus height, (7) width_neck_basal, (8) width_head, (9) thickness_sigmoind_notch, (10) angle_posteriorline-notchpoint, (11) high_neck_new_classification.

Statistical analysis was performed in Statgraphics Centurion Version 18.1.12 (StarPoint Technologies. INC., Falls Church, VA, USA). The relation of categorical data was tested by the χ^2 independence test and quantitative data was analyzed by ANOVA as a detected normal distribution with stable variance or by the Kruskal–Wallis test. The significance level was established as $p < 0.05$.

3. Results

A total of 499 models of the condylar process were obtained. Three hundred sixty-seven models from the fan-beam tomography and 132 models from the cone-beam tomography were created. Seventy-two women and 60 men were examined with the cone-beam tomography, and 110 women and 257 men were examined with the fan-beam tomography. The χ^2 test of independence showed that more men than women were tested statistically ($p < 0.05$). The patients tested with CBCT were of the same age as the patients tested with fan-beam tomography ($p > 0.05$). The median age of the patients examined with CBCT was 40 ± 14.5 and patients examined with fan-beam tomography was 41 ± 18.9 (Figure 2).

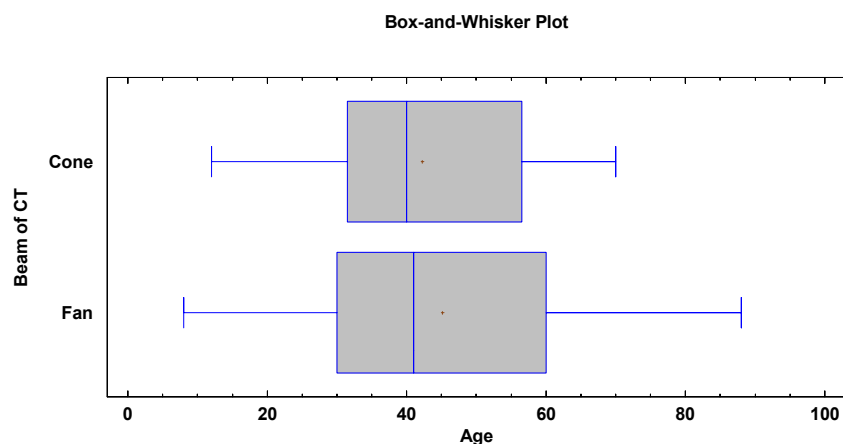

Figure 2. Results showing statistically insignificant ($p > 0.05$) differences between the age of patients and the type of computer tomography (CT) subjected to segmentation.

Among the measurements analyzed (Table 2) with the Kruskal–Wallis test, the distance_sigmoidnotch-necktop measurement did not show statistically significant differences between the models generated on the basis of cone-beam tomography and fan-beam tomography. Statistically significant differences between the two types of tomography were obtained for the length_neck_top, width_neck_basal, and thickness_sigmoid_notch measurements ($p < 0.05$).

Table 2. Obtained measurement results of the condylar process of the mandible in the two radiological imaging techniques.

Measurement Names	FBCT Mean $\pm$ SD	CBCT Mean $\pm$ SD	Statistical Significance
Length_neck_basal	21.27 $\pm$ 2.57	19.74 $\pm$ 2.45	$p < 0.05$
Length_neck_top	12.07 $\pm$ 1.79	11.21 $\pm$ 1.47	$p < 0.05$
Distance_sigmoidnotch-necktop	14.91 $\pm$ 3.16	14.3 $\pm$ 2.76	n.s.
Height_neck	10.26 $\pm$ 2.8	10.19 $\pm$ 2.59	n.s.
Length_neck_middle	13.18 $\pm$ 1.89	12.33 $\pm$ 1.66	$p < 0.05$
Ramus height	69.61 $\pm$ 5.93	66.44 $\pm$ 5.46	$p < 0.05$
Width_neck_basal	10.29 $\pm$ 3.13	9.22 $\pm$ 2.46	$p < 0.05$
Width_head	20.74 $\pm$ 2.44	19.64 $\pm$ 2.45	$p < 0.05$
Thickness_sigmoid_notch	2.15 $\pm$ 0.81	1.71 $\pm$ 0.53	$p < 0.05$
Angle_posteriorline-notchpoint	37.95 $\pm$ 18.77	34.54 $\pm$ 18.64	n.s.
Height_neck_new_classification	14.56 $\pm$ 2.88	13.94 $\pm$ 2.79	n.s.

FBCT—fan-beam computer tomography; CBCT—cone-beam computer tomography; SD—standard deviation.

For the measurements analyzed with the ANOVA test, no statistically significant differences were found depending on the type of tomography for the measurements: height_neck, height_neck_new_classification, and the condyle angulation. However, statistically significant differences were found for the measurements of the Ramus height, width_head, length_neck_middle, and length_neck_basal ($p < 0.05$) (Figure 3).





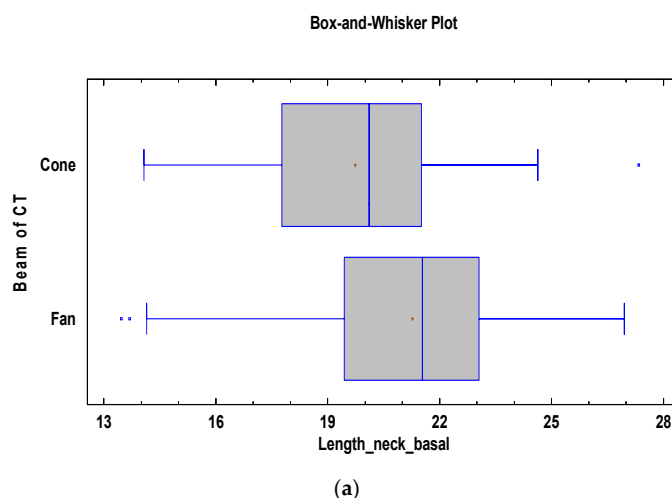

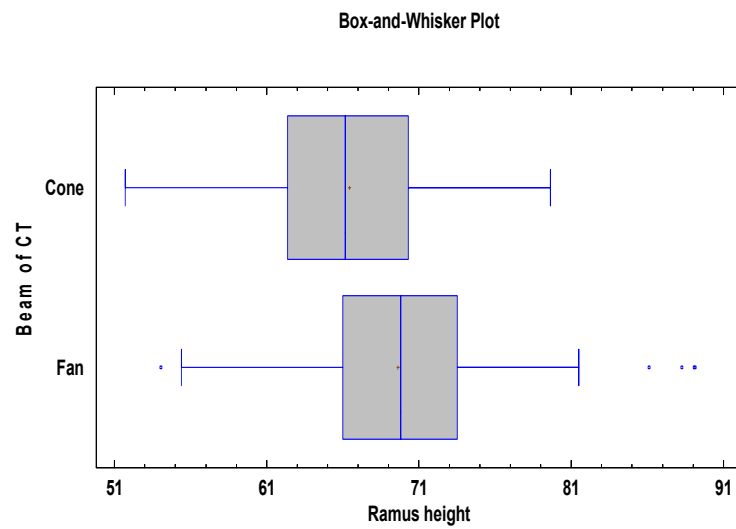

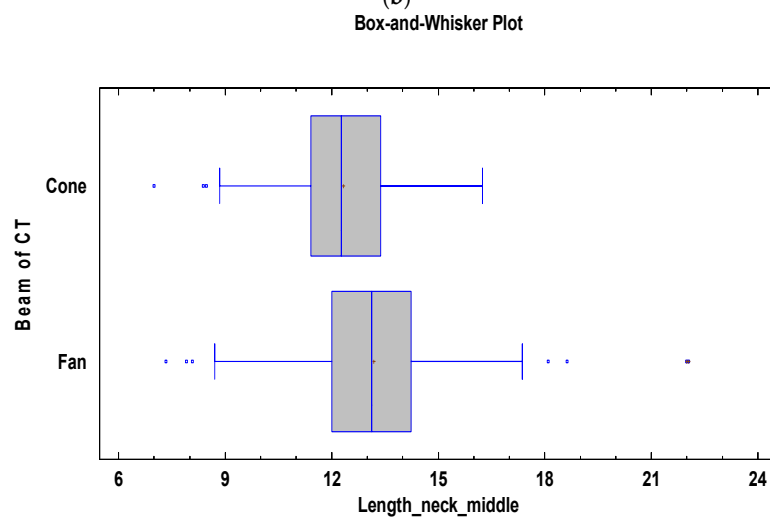

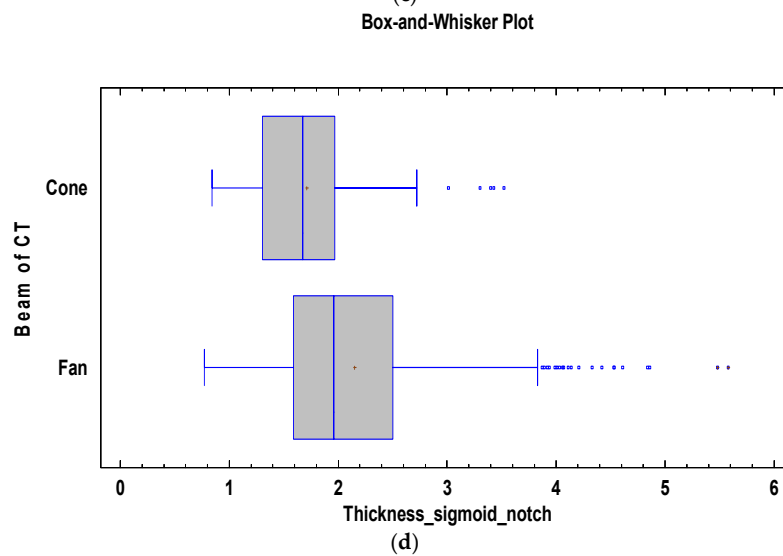

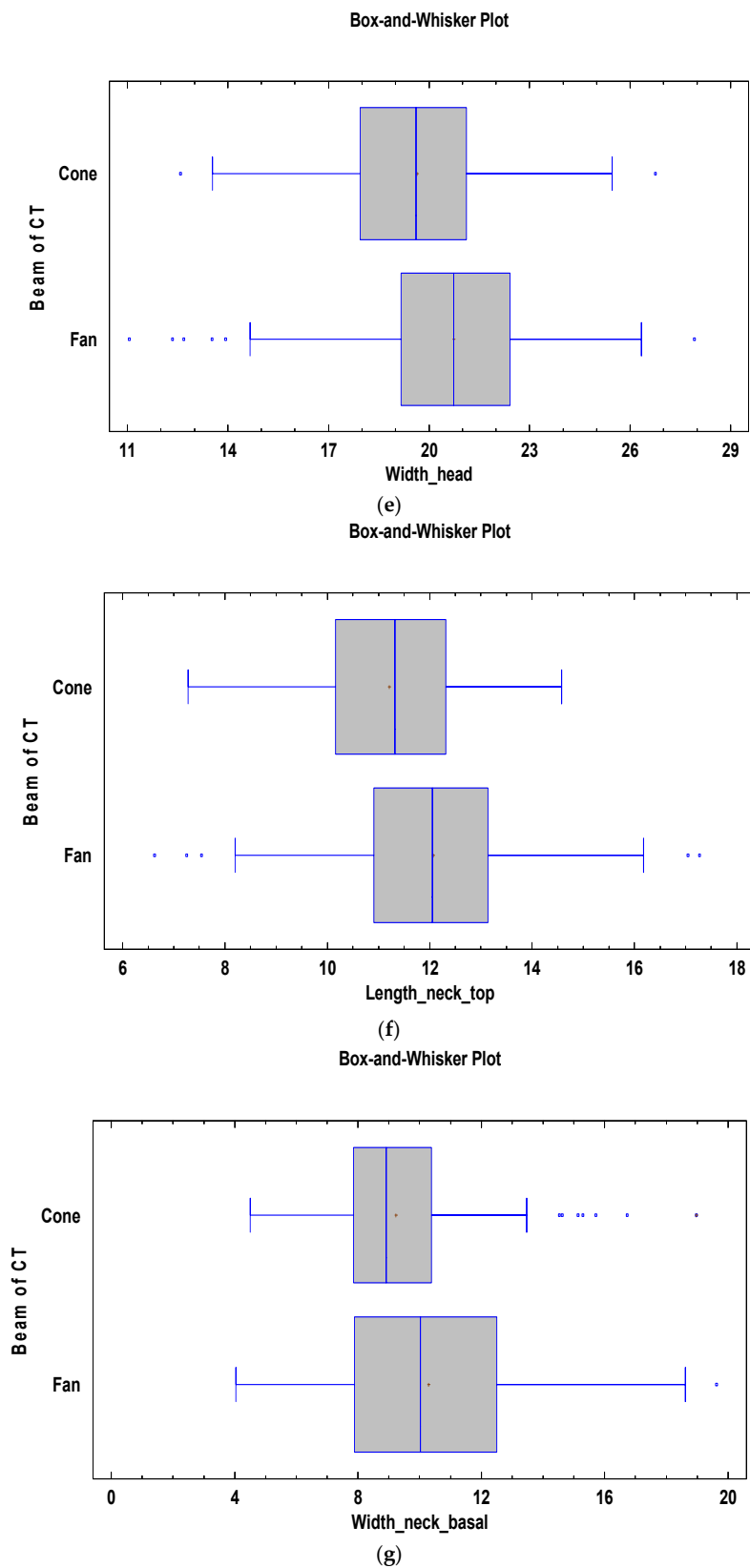

Figure 3. Results showing statistically significant ($p < 0.05$) differences between measurements: Length_neck_basal (a), Ramus height (b), Length_neck_middle (c), Thickness_sigmoid_notch (d), Width_head (e), Length_neck_top (f), Width_neck_basal (g) depending on the CT type subjected to segmentation.

4. Discussion

4.1. Differences in CBCT and FBCT Segmentation

Segmentation is the process of converting a multi-bit computed tomography image into a single-bit 3D model. Its accuracy depends directly on the resolution of the tomography [20,21]. The noticeably greater contrast between soft tissue and bone makes FBCT easier to segment than CBCT [22]. This conclusion is consistent with the results obtained in our research. Differences in CBCT segmentation also result from a variety of settings, particularly the voxel resolution [20,23]. There are still only a few studies comparing the accuracy of CBCT and FBCT segmentation performed in vivo [24]. Tests performed on dry skulls or cadavers do not fully reflect the problem of segmentation of CT examinations obtained from living humans [22].

Images obtained from FBCT segmentation are characterized by a more accurate representation of the compact bone structure; however, this examination is more susceptible to the appearance of artifacts, e.g., resulting from the presence of metal prosthetics in the oral cavity [24,25]. This can make it difficult to obtain accurate measurements in the dental area.

Vandenbergh et al. compared models of toothless alveolar processes of the maxilla and the mandible. They found similar accuracy for the models obtained from the segmentation of CBCT and FBCT. However, they drew attention to the differences between the models obtained from the CBCT studies. The differences were revealed especially when using different exposition times and voxel resolutions [26]. Hassan et al. noted that the quality of the models created as a result of CBCT segmentation was significantly influenced by the field of view (FoV) applied [22]. A smaller imaging field is characterized by greater accuracy of the obtained images. In maxillofacial traumatology, it is necessary to use the highest possible FoV to visualize the entire facial skeleton, which may translate the results into a decreased accuracy for CBCT-based diagnoses. Our CBCT FoVs were relatively large (17×13.5 cm), which may be one of the probable reasons for the differences in the measurements obtained.

The studies conducted by Wang et al. [27] allowed for the obtainment of a higher accuracy of mapping anatomical structures because of the adoption of the random forests method [28]. They obtained a CBCT and FBCT image segmentation protocol. However, this study had some limitations, which include: a small group size and a susceptibility to the presence of metal artifacts.

Kainmueller et al. studied the accuracy of segmentation of the inferior alveolar canal on the basis of 105 CBCTs. They noticed that the largest errors in segmentation arose in the area of mental protuberance and the condyles [29]. Gollmer et al. arrived at a similar conclusion in their work while examining 30 models of the lower jaw based on CBCT segmentation [30]. The proposed explanation is related with the fringe of the field of view, which is associated with greater susceptibility to interference. The results obtained by the authors are consistent with the results obtained in our work.

4.2. Anatomical Measurements in CBCT- and FBCT-Based Models

Some authors agree that CBCT underestimates the measurement results [1,31], as was noticed in this study. Lascalea et al., comparing the linear measurements obtained in CBCT-based models with the actual measurements of dry skulls, concluded that CBCT images underestimate the real distances [32], which is consistent with the results of our research in the regions of the condyle neck base, the middle neck, the top neck, the sigmoid notch, and the mandible head. The differences are especially visible in the craniofacial regions where the bone is very thin (e.g., the sigmoid notch area of mandible) [31]. Our study confirms such a relationship. This can be explained by the partial volume effect (PVE) based on the estimation of the gray level of individual voxels, which, in the case of CBCT images, may lead to an incorrect assignment of voxels of the cortical and spongy bone and, in consequence, may change the final image [23,33].

Gomes et al. compared images of the condylar processes and mandibular heads obtained from FBCT and CBCT segmentation in patients qualified for condylar resection and prosthetic joint replacement [34]. The authors obtained similar results comparing 4002 correspondent surface mesh points of models obtained from CBCT and FBCT segmentation. They emphasized that the differences were <1 mm. However, it is noteworthy that the authors did not compare areas of the thin cortex-like sigmoid notch.

4.3. Clinical Implications

In the practice of an oral surgeon, the results obtained may affect, for example, the rigidity of the fracture fixation performed. Following the image of the cone-beam tomography in the area of the thin bone, the surgeon may decide to use shorter screws for fracture osteosynthesis to avoid through and through osteosynthesis. The use of a shorter screw adversely affects the pull-out force of the miniplate [35,36] and the screws [34,37,38].

5. Conclusions

The indisputable advantage of cone-beam computer tomography is the lower dose of radiation taken by patients during the examination. CBCT parameters such as FoV, voxel width, and exposure time should be taken into account and special care should be taken when using it as a basis for treatment planning in the region of thin bone and in cases where accuracy less than 1 mm is indicated. This is because of the undersizing of anatomical elements in comparison with fan-beam computer tomography.

Author Contributions: Conceptualization, M.K.; Data curation, B.B.-K.; Investigation, B.B.-K.; Methodology, M.K.; Project administration, M.K.; Resources, B.B.-K.; Software, B.B.-K.; Supervision, M.K.; Visualization, B.B.-K.; Writing—original draft, B.B.-K.; Writing—review & editing, M.K. All authors have read and agreed to the published version of the manuscript.

Funding: This research was funded by the Medical University of Lodz grant numbers: 503-1-138-01-503-51-001-17, 503-1-138-01-503-51-001-18, and 503-1-138-01-503-51-001-19-00.

Institutional Review Board Statement: The study was conducted according to the guidelines of the Declaration of Helsinki, and approved by the bioethics committee at the Medical University of Lodz (numbers: RNN/125/15/KE 19/05/2015 and RNN/738/12/KB 20/11/2012).

Informed Consent Statement: Not applicable.

Data Availability Statement: Data sharing is not applicable to this article.

Acknowledgments: Thanks to Mariusz Kochanowski, for delivering the cone-beam tomography for the purpose of the study.

Conflicts of Interest: The authors declare no conflicts of interest.

References

1. Loubele, M.; Maes, F.; Schutyser, F.; Marchal, G.; Jacobs, R.; Suetens, P. Assessment of bone segmentation quality of cone-beam CT versus multislice spiral CT: A pilot study. *Oral Surg. Oral Med. Oral Pathol. Oral Radiol. Endodontol.* **2006**, *102*, 225–234, doi:10.1016/j.tripleo.2005.10.039.
2. Tanimoto, H.; Arai, Y. The effect of voxel size on image reconstruction in cone-beam computed tomography. *Oral Radiol.* **2009**, *25*, 149–153, doi:10.1007/s11282-009-0019-8.
3. Kozakiewicz, M. Computer-aided orbital wall defects treatment by individual design ultrahigh molecular weight polyethylene implants. *J. Cranio-Maxillo-Fac. Surg. Off. Publ. Eur. Assoc. Cranio-Maxillo-Fac. Surg.* **2014**, *42*, 283–289, doi:10.1016/j.jcms.2013.05.015.
4. Kozakiewicz, M.; Wach, T.; Szymor, P.; Zieliński, R. Two different techniques of manufacturing TMJ replacements-A technical report. *J. Cranio-Maxillo-Fac. Surg. Off. Publ. Eur. Assoc. Cranio-Maxillo-Fac. Surg.* **2017**, *45*, 1432–1437, doi:10.1016/j.jcms.2017.06.003.
5. Zieliński, R.; Malińska, M.; Kozakiewicz, M. Classical versus custom orbital wall reconstruction: Selected factors regarding surgery and hospitalization. *J. Cranio-Maxillo-Fac. Surg. Off. Publ. Eur. Assoc. Cranio-Maxillo-Fac. Surg.* **2017**, *45*, 710–715, doi:10.1016/j.jcms.2017.02.008.
6. Sukovic, P. Cone beam computed tomography in craniofacial imaging. *Orthod. Craniofac. Res.* **2003**, *6*, 31–36, doi:10.1034/j.1600-0544.2003.259.x.

7. Maloney, K.D.; Rutner, T. Virtual Surgical Planning and Hardware Fabrication Prior to Open Reduction and Internal Fixation of Atrophic Edentulous Mandible Fractures. *Cranio-maxillofac. Trauma Reconstr.* **2019**, *12*, 156–162, doi:10.1055/s-0039-1677723.
8. Zawislak, E.; Olejnik, A.; Frątczak, R.; Nowak, R. Impact of Osteotomy in Surgically Assisted Rapid Maxillary Expansion Using Tooth-Borne Appliance on the Formation of Stresses and Displacement Patterns in the Facial Skeleton—A Study Using Finite Element Analysis (FEA). *Appl. Sci.* **2020**, *10*, 8261.
9. Kwon, K.-J.; Seok, H.; Lee, J.-H.; Kim, M.-K.; Kim, S.-G.; Park, H.-K.; Choi, H.-M. Calcium pyrophosphate dihydrate deposition disease in the temporomandibular joint: Diagnosis and treatment. *Maxillofac. Plast. Reconstr. Surg.* **2018**, *40*, 19.
10. Berglund, C.; Ekströmer, K.; Abtahi, J. Primary Chronic Osteomyelitis of the Jaws in Children: An Update on Pathophysiology, Radiological Findings, Treatment Strategies, and Prospective Analysis of Two Cases. *Case Rep. Dent.* **2015**, *2015*, 152717, doi:10.1155/2015/152717.
11. Goutzanis, L.; Chatzichalepli, C.; Avgoustidis, D.; Papadopoulos, P.; Donta, C. Extraoral surgical removal of an ectopic impacted third molar of the mandible. Report of a case. *J. Clin. Exp. Dent.* **2020**, *12*, e615–e619.
12. Chen, Y.; Zhang, X.; Wang, M.; Jiang, Q.; Mo, A. Accuracy of Full-Guided and Half-Guided Surgical Templates in Anterior Immediate and Delayed Implantation: A Retrospective Study. *Materials* **2020**, *14*, 26, doi:10.3390/ma14010026.
13. Franchina, A.; Stefanelli, L.V.; Maltese, F.; Mandelaris, G.A.; Vantaggiato, A.; Pagliarulo, M.; Pranno, N.; Brauner, E.; De Angelis, F.; Di Carlo, S. Validation of an Intra-Oral Scan Method Versus Cone Beam Computed Tomography Superimposition to Assess the Accuracy between Planned and Achieved Dental Implants: A Randomized In Vitro Study. *Int. J. Environ. Res. Public Health* **2020**, *17*, 9358.
14. Li, C.; Lin, L.; Zheng, Z.; Chung, C.-H. A User-Friendly Protocol for Mandibular Segmentation of CBCT Images for Superimposition and Internal Structure Analysis. *J. Clin. Med.* **2021**, *10*, 127, doi:10.3390/jcm10010127.
15. Olszewski, R. Artifacts related to cone beam computed tomography technology (CBCT) and their significance for clinicians: Illustrated review of medical literature. *Nemesis* **2020**, *11*, 1–29, doi:10.14428/nemesis.v11i1.54393.
16. Fourie, Z.; Damstra, J.; Gerrits, P.O.; Ren, Y. Evaluation of anthropometric accuracy and reliability using different three-dimensional scanning systems. *Forensic Sci. Int.* **2011**, *207*, 127–134, doi:10.1016/j.forsciint.2010.09.018.
17. Newhauser, W.; Jones, T.; Swerdloff, S.; Newhauser, W.; Cilia, M.; Carver, R.; Halloran, A.; Zhang, R. Anonymization of DICOM electronic medical records for radiation therapy. *Comput. Biol. Med.* **2014**, *53*, 134–140, doi:10.1016/j.compbiomed.2014.07.010.
18. Baillard, C.; Barillot, C. Robust 3D Segmentation of Anatomical Structures. *Med. Image Comput. Comput. Interv.* **2000**, *2000*, 236–245.
19. Neff, A.; Cornelius, C.P.; Rasse, M.; Torre, D.D.; Audigé, L. The comprehensive AOCMF classification system: Condylar process fractures-Level 3 tutorial. *Cranio-maxillofac. Trauma Reconstr.* **2014**, *7*, S44–S58, doi:10.1055/s-0034-1389559.
20. Van Dessel, J.; Nicolielo, L.F.P.; Huang, Y.; Slagmolen, P.; Politis, C.; Lambrechts, I.; Jacobs, R. Quantification of bone quality using different cone beam computed tomography devices: Accuracy assessment for edentulous human mandibles. *Eur. J. Oral Implantol.* **2016**, *9*, 411–424.
21. Olszewski, R.; Szymor, P.; Kozakiewicz, M. Accuracy of three-dimensional, paper-based models generated using a low-cost, three-dimensional printer. *J. Cranio-Maxillo-Fac. Surg. Off. Publ. Eur. Assoc. Cranio-Maxillo-Fac. Surg.* **2014**, *42*, 1847–1852, doi:10.1016/j.jcms.2014.07.002.
22. Hassan, B.; Couto Souza, P.; Jacobs, R.; de Azambuja Berti, S.; van der Stelt, P. Influence of scanning and reconstruction parameters on quality of three-dimensional surface models of the dental arches from cone beam computed tomography. *Clin. Oral Investig.* **2010**, *14*, 303–310, doi:10.1007/s00784-009-0291-3.
23. Molen, A.D. Considerations in the use of cone-beam computed tomography for buccal bone measurements. *Am. J. Orthod. Dentofac. Orthop.* **2010**, *137*, S130–S135, doi:10.1016/j.ajodo.2010.01.015.
24. Patcas, R.; Markic, G.; Müller, L.; Ullrich, O.; Peltomäki, T.; Kellenberger, C.J.; Karlo, C.A. Accuracy of linear intraoral measurements using cone beam CT and multidetector CT: A tale of two CTs. *Dentomaxillofac. Radiol.* **2012**, *41*, 637–644, doi:10.1259/dmfr/21152480.
25. Loubele, M.; Maes, F.; Jacobs, R.; Van Steenberghe, D.; White, S.C.; Suetens, P. Comparative study of image quality for MSCT and CBCT scanners for dentomaxillofacial radiology applications. *Radiat. Prot. Dosim.* **2008**, *129*, 222–226, doi:10.1093/rpd/ncn154.
26. Vandenberghe, B.; Luchsinger, S.; Hostens, J.; Dhoore, E.; Jacobs, R. The influence of exposure parameters on jawbone model accuracy using cone beam CT and multislice CT. *Dentomaxillofac. Radiol.* **2012**, *41*, 466–474, doi:10.1259/dmfr/81272805.
27. Wang, L.; Gao, Y.; Shi, F.; Li, G.; Chen, K.-C.; Tang, Z.; Xia, J.J.; Shen, D. Automated segmentation of dental CBCT image with prior-guided sequential random forests. *Med. Phys.* **2016**, *43*, 336, doi:10.1118/1.4938267.
28. Breiman, L. Random Forests. *Mach. Learn.* **2001**, *45*, 5–32, doi:10.1023/A:1010933404324.
29. Kainmueller, D.; Lamecker, H.; Seim, H.; Zinser, M.; Zachow, S. *Automatic Extraction of Mandibular Nerve and Bone from Cone-Beam CT Data BT-Medical Image Computing and Computer-Assisted Intervention—MICCAI 2009*; Yang, G.-Z., Hawkes, D., Rueckert, D., Noble, A., Taylor, C., Eds.; Springer: Berlin/Heidelberg, Germany, 2009; pp. 76–83.
30. Gollmer, S.T.; Buzug, T.M. Fully automatic shape constrained mandible segmentation from cone-beam CT data. In Proceedings of the 2012 9th IEEE International Symposium on Biomedical Imaging (ISBI), Barcelona, Spain, 2–5 May 2012; pp. 1272–1275.
31. Shokri, A.; Jamalpour, M.R.; Eskandarloo, A.; Godiny, M.; Amini, P.; Khavid, A. Performance of Cone Beam Computed Tomography Systems in Visualizing the Cortical Plate in 3D Image Reconstruction: An In Vitro Study. *Open Dent. J.* **2018**, *12*, 586–595, doi:10.2174/1874210601812010586.

32. Lascala, C.A.; Panella, J.; Marques, M.M. Analysis of the accuracy of linear measurements obtained by cone beam computed tomography (CBCT-NewTom). *Dentomaxillofac. Radiol.* **2004**, *33*, 291–294, doi:10.1259/dmfr/25500850.
33. Chakeres, D.W. Clinical significance of partial volume averaging of the temporal bone. *AJNR. Am. J. Neuroradiol.* **1984**, *5*, 297–302.
34. Gomes, L.R.; Gomes, M.R.; Gonçalves, J.R.; Ruellas, A.C.O.; Wolford, L.M.; Paniagua, B.; Benavides, E.; Cevdanes, L.H.S. Cone beam computed tomography-based models versus multislice spiral computed tomography-based models for assessing condylar morphology. *Oral Surg. Oral Med. Oral Pathol. Oral Radiol.* **2016**, *121*, 96–105, doi:10.1016/j.oooo.2015.10.015.
35. Polat, M.E.; Dayi, E. In vitro evaluation of the effects of different fixation methods on stabilization of mandibular body fractures. *J. Craniofac. Surg.* **2019**, *30*, 1444–1447, doi:10.1097/SCS.0000000000005385.
36. Kozakiewicz, M.; Zieliński, R.; Konieczny, B.; Krasowski, M.; Okulski, J. Open Rigid Internal Fixation of Low-Neck Condylar Fractures of the Mandible: Mechanical Comparison of 16 Plate Designs. *Materials* **2020**, *13*, 1953, doi:10.3390/ma13081953.
37. Kozakiewicz, M.; Świniarski, J. Treatment of high fracture of the neck of the mandibular condylar process by rigid fixation performed by lag screws : Finite element analysis Leczenie wysokiego złamania szyjki wyrostka kłykciowego żuchwy poprzez sztywne unieruchomienie śrubami–analiza. *Dent. Med. Probl.* **2017**, *54*, 223–228, doi:10.17219/dmp/75907.
38. Kozakiewicz, M.; Sołtysiak, P. Pullout force comparison of selected screws for rigid fixation in maxillofacial surgery. *Dent. Med. Probl.* **2017**, *54*, 129–133, doi:10.17219/dmp/73718.